REVIEW

# Ehrlichioses and anaplasmoses: (re)emerging tickborne zoonoses in humans and in animals

E. SIDOTI, G. TRINGALI

Department of Sciences for Health Promotion "G. D'Alessandro", Polyclinic, University of Palermo, Italy

#### Key words

Ehrlichioses • Anaplasmoses • Tick-borne zoonoses

### Introduction

One cannot but point out that the variety of topics related to zoonoses, and in particular zoonoses transmitted by ticks, is fascinating and ranges from environmental to clinical sciences, also in emergency situations, from veterinary sciences to human epidemiology, in a finely woven network of interactive ecological, social and health factors. Anthropic and cultural factors are correlated to the presence and distribution of zoonoses and, in most cases, become risk factors themselves. The epidemiology of zoonoses is, in fact, closely tied to the socio-economic conditions and the characteristics of the different rural areas, where complex interrelations and close living conditions exist between men and animals and are often unavoidable.

In recent years the situation has become even worse, making zoonoses one of the most serious problems of Public Health. The list of zoonoses is extensive and the agents responsible for infection include bacteria, fungi, chlamydiae, rickettsiae, viruses and protozoa, transmitted by faeces, food, animal bites or inoculations by arthropods. The role of arthropods is significant and is in constant expansion. Human activities modify the ecological balance and facilitate an increase in arthropods and, consequently, the spread of pathogens they transmit with their relative pathologies [1-3]. Because of the vast range of hosts among pets and wild animals, it is very difficult to control arthropods and their respective pathologies. The same tick may have different specificities of hosts, the same host may be parasitized by various species of ticks. Mammals, birds, and reptiles can be hosts for ticks, which transmit more pathogens than any other vector and can guarantee the transmission and continuance in nature even by transtadial or transovarial means. In recent years, moreover, the epidemiology of arthropods has changed: new forms of transmission have been described and new pathogens have been isolated [4-8].

#### **Bioecology of ehrlichiae**

*Ehrlichiae* are obligate, gram-negative, intracellular bacteria. Inside the cells the initial bodies and the morulae can be identified and can be stained with Romanowsky method (acidophilic staining), Gimenez method (azurophilic granules) or with acridine orange [9]. They are present in the blood in the acute phase and can be isolated from it. The developmental cycle takes place between mammals and arthropod vectors, ticks, which have also demonstrated transtadial transmission. Ecological and anthropic factors determine the distribution of arthropod vectors and their consequent, correlated pathologies. Geographic factors, the physical environment, the composition of the ground cover, the biodiversity of the flora, the hydrology and humidity of the ground, the distribution and density of the fauna that acts as a reservoir and other ecological variables can act as predictors to build probability models of the distribution of vectors and their pathogen hosts [10]. The role of wildlife in supporting the diffusion of zoonoses was recently described [11, 12]. The detection of the presence of antibody reactivity in human and animal serums is used to monitor the circulation of the pathogens and their vectors. In the USA the growth of the white-tailed deer, Odocoileus virginianus during the last century has been connected to the simultaneous increase of the population of Amblyomma and its pathogen hosts. The white-tailed deer is an essential host in the evolutive stages of Amblyomma, and acts as a reservoir for Ehrlichia chaffeensis (E. chaffeensis), Ehrlichia ewingii (E. ewingii), Borrelia lonestari and others [13-15]. The racoon (Procyonis lotor) is also present in the epidemiology of Ehrlichia [16]. Rhipicephalus sanguineus (R. sanguineus) is mainly responsible for the transmission of the agent Ehrlichia canis (E. canis), while Amblyomma americanum (A. americanum – lonestar tick) is responsible for the transmission of Human Monocytic Ehrlichiosis (HME) and of Human Ehrlichiosis Ewingii (HEE) agents. The transmission of Human Granulocytotropic Anaplasmosis (HGA) has as a vector the tick Ixodes scapularis (I. scapularis – black-legged tick) in the eastern USA, Ixodes pacificus (I. pacificus) along the US west coast and, prevalently, Ixodes ricinus (I. ricinus) in Europe. Other Ixodidae have also been included in the list of possible or suspected vectors of Ehrlichia and Anaplasma. Anaplasma phagocytophilum (A. phagocytophilum) was identified in Ixodes exagonus (5,9%) in the Netherlands (17), in Ixodes persulcatus (4%) in northeastern China [18], in Inner Mongolia and in the Heilongjiang Province [19], in Korea (1%)

with E. chaffeensis as well [20], in Japan (1%) [21], in eastern Europe (2,4%) [22]. This agent was also associated with Ixodes spinipalpis in the USA [23,24], Ixodes trianguliceps in the United Kingdom [25] and reported in Ixodes ventalloi in Portugal [26] and in Ixodes dammini removed from a patient with HGA [27]. A. phagocytophilum was detected in Dermacentor silvarum [18], in Dermacentor reticulatus (D. reticulatus) in Austria [28], in Dermacentor variabilis (D. variabilis) in California [29]. D. reticulatus was found to occur at far more sites than previously known in Germany [30] and was reported to be the major tick species attacking dogs in the Warsaw area [31]. The competency of D. reticulatus as a vector of Anaplasma, however, has yet to be demonstrated. Wild rodents were thought to be implicated in tick-rodent cycles and the prevalence of A. phagocytophilum in alternate ticks beside the known vector species was supposed to be attributable to a secondary maintenance cycle in relatively host specific, usually nonhuman-biting ticks and their hosts [32].

# Canine ehrlichiosis (E. canis, E. ewingii)

E. canis and E. ewingii, belonging to the family Anaplasmataceae, genus Ehrlichia, are the agents respectively of Canine Ehrlichiosis (CE) and Canine Granulocytic Ehrlichiosis (CGE). E. canis circulates widely in dogs. Its vector is R. sanguineus. Symptoms of the illness observed clinically in dogs include fever, asthenia and anorexia, nasal discharge, red rheumy eyes, splenomegaly, lymphadenopathy, dyspnea. There is also damage to the liver, signs of haemorrhage, epistaxis, haematuria and melena, thrombocytopenia with hypogranulocytosis [33]. The infection was documented in the Mediterranean area, Israel, Egypt, Tunisia, Portugal, Spain, Greece [34-39], but also in Germany, Switzerland, UK, Sweden, Poland, The Netherlands [40-45] and in different parts of Africa, India, South-East Asia [46, 47]. In Italy, initially in Sicily and later in Sardinia and then in all of Italy: from 50 to 72% of the dogs examined tested positive; the mortality oscillated between 6 and 12% [48-50]. Army dogs in Senegal had a 49 to 85% positivity, 50% in Chad and 46% in Zimbabwe. Clinical and serological data from Israel and Morocco showed an elevated prevalence and an elevated mortality [51-53]. In Oklahoma from 3 to 6% of the dogs examined tested positive to PCR for E. canis, E. ewingii, E. chaffeensis. PCR positivity was also observed in various species of ticks (R. sanguineus, D. variabilis, Anaplasma americanum) [54]. In Sicily, antibody reactivity to E. canis was found in 55% of stray dogs and in 11% of pet dogs: these data evidenced an intense circulation of the agent in unprotected environments. On the contrary, human serums, taken from feverish patients and healthy blood donors, tested negative for E. canis and E. chaffeensis, despite the proved presence and the high density of the arthropod vector, Rhipicephalus [55]. Recent studies carried out in Brazil on haemorrhagic and thrombocytopenic dogs revealed an elevated incidence of E. canis

infections, but also the presence of *Babesia* and *Anaplasma platys* [56], and in the south-east (Saõ Paolo) a study on a group of dogs showed an 80% positivity to PCR for *E. canis* [57]. An intense circulation of *E. canis* was found in Thailand and in Cameroon, revealing a considerable circulation of strains of *E. canis* but also of *E. ewingii*, identical in the genetic sequence to North American strains [58-60]. Studies conducted in Israel suggested that some symptoms observed in *E. canis* infections can be attributed to immune complexes and to the presence of antiplatelet antibodies [61]. A form of recurrent pyodermitis from positive coagulase *Staphylococcus intermedius*, linked to chronic Ehrlichiosis, has been described, especially in German shepherd [62].

# **Human ehrlichioses**

Between the 1980s and early 2000s, new agents of the *Order Rickettsiales* were identified in the world. Some tick-borne species were isolated before their pathogenic role in men was recognized. *Rickettsia parkeri*, among others, was classified as a pathogen for men sixty years after it had been isolated in ticks. *Rickettsia felis*, a new *Rickettsia* in the Spotted Fever group, was associated with fleas as vectors and only recently was its pathogenicity for men identified [7, 8, 63]. *Rickett-sia ambliommi* was identified as a possible cause of a rickettsiosis previously reported as Rocky Mountain Spotted Fever [64].

*Ehrlichia* and *Anaplasma*, gram-negative, intracellular, wide-spread micro-organisms, already classified in the *Rickettsiaceae* and considered to be of prevalent veterinarian interest were recently associated with numerous clinical evidences in men, revealing a diffusion in the human sphere which is much greater than previously believed [65].

Human ehrlichiosis and anaplasmosis, refer to infections with at least three different bacteria, obligate intracellular parasites, belonging to 2 genera of the family Anaplasmataceae: E. chaffeensis, E. Ewingii, two species of the genus Ehrlichia, and A. phagocytophilum, of the genus Anaplasma. A new species with strong tropism for mononuclear WBC was isolated in 1991 by a recruit with febrile syndrome at Fort Chaffee in Arkansas. The illness, called HME, was attributed to a new Ehrlichia: E. chaffeensis [66]. In 1994 another species identified in the morulae of granulocytes was isolated from patients in Minnesota and Wisconsin (in some cases resulting in death), believed to be similar to Ehrlichia equi (E. equi) or Ehrlichia phagocytophila (E. phagocytophila) and called Human Granulocytotropic Ehrlichiosis agent, today an Anaplasmosis (HGA), caused by A. phagocytophilum [67]. Since then nearly 4500 cases of HME have been reported in the southeastern United States and nearly 3000 cases of HGA in the western and northeastern USA. E. ewingii was, in 1999, recognized as agent of another human Ehrlichiosis (HEE) [68]. The incidence of these infections is increasing constantly where the appropriate tick vectors

are found and is connected to the increase in arthropod populations. The diseases have non-specific clinical signs and important laboratory data (thrombocytopenia, leukopenia, hypertransaminasemia), common to the three infections. Dermatologic manifestations may help in sustaining a suspected diagnosis [69]. Infections are more prevalent and may have severe clinical picture and lethal outcome in immuno-compromised hosts, in particular in HIV infections [70]. The practical challenge is posed by the difficult diagnostic dilemma with the insurgence of clinical signs. The clinical suspicion of a tick bite and the orientation towards the possible infective agents becomes extremely important. Beginning antibiotic treatment promptly, when it is more efficacious and can resolve the situation, can help prevent undesirable consequences [71]. Human cases require for confirmation to be defined by some essential characteristic: fever with history of exposure to tick or tick bite; at least  $a \ge 4$  fold increase of antibody titre in acute and convalescent sera; positive PCR and sequencing of the amplicons demonstrating specific DNA or isolation of the agent from blood. A group of specialists and experts of the CDC in Atlanta, GA, have developed guidelines for health workers which focus on the practical aspects related to the diagnosis of tick-borne rickettsial diseases (Rickettsiales Order) and concerning the epidemiology, clinical approach, treatment and laboratory diagnosis [72]. In Europe, the ESCMID Study Group on Coxiella, Anaplasma, Rickettsia and Bartonella, has also published comprehensive guidelines for the diagnosis of tick-borne bacterial diseases, to help clinicians and microbiologists in diagnosing and have a better understanding of these infections [73].

#### HME, E. chaffeensis

After the initial findings at the beginning of the 1990s, as reported above, the number cases of HME reported to the CDC amounted to several thousand. In Georgia serological, cell culture and molecular identification tests demonstrated a prevalence of as high as 92% of infection in white-tailed deer (Odocoileus virginianus), but an elevated prevalence was also shown in racoons (Procyonis lotor) and in opossums (Didelphis virgilianus). A considerable presence of E. chaffeensis was reported in the dominant tick species A. americanum [13-16, 74]. In Europe, the illness was suspected based upon serological tests in Portugal, in Spain, in Belgium, in the UK [75-77], but this disease has never been proven. The most significant clinical data are undifferentiated fever, accompanied by one or more systemic manifestations: general malaise and cephalea (90%), myalgia, nausea and vomiting (70/80%), arthralgia, diarrhea and abdominal pain; rash is less common than in rickettsioses (20%), interstitial pneumonia and cough (30%), lymphoadenopathy and stupor (15%). Mortality is around 10%. Laboratory data show: leukopenia, thrombocytopenia, anemia, hypertransaminasemia, CRP, elevated ESR, hyperbilirubinemia, hypercreatininemia [78]. Some patients developed a systemic involvement, neurological symptoms or focus deficit. Cases of paralysis of the trochlear nerve and evidence of lymphocytic meningitis [79], and severe myocarditis were reported [80]. Severe infections from *E. chaffeensis* were described in transplanted and immuno-deficient patients [81]. HME causes a serious syndrome in children, state of shock, with kidney failure and respiratory difficulty, cognitive deficit and neurological symptoms [82]. A pediatric case from Venezuela was also recently reported [83]. *E. chaffeensis* may also infect dogs. The infection was first reported in dogs in the USA and, recently, was identified in South America [84].

# HGA, A. phagocytophilum

The first patient to have recognized HGA was hospitalized in Duluth, Minnesota in 1990. However the infection remained undefined until this new species was detected in 1994, in 12 patients from Minnesota and Wisconsin who had cytoplasmic inclusions (morulae) in the leukocytes, and not in the monocytes. There was an immune response reactive to this species and negative for E. chaffeensis [67]. This micro-organism was initially, related to *E. phagocytophila* and to *E .equi* [85]. The main vector has been identified as *I. scapularis* in the eastern quadrant of USA and I. pacificus in the west coast. Most cases of HGA have been contracted in geographic regions that are endemic for Lyme borreliosis as the host arthropods for A. phagocytophilum are also vectors for Borrelia burgdorferi. Human anaplasmosis is an acute infection, with incubation period of 5-21 days, occurring prevalently between April and October. Male patients outnumber female patients and about 75% had a tick bite prior to their illness. Differently from rickettsiosis, there is no eschar where inoculation took place. Clinical and laboratory data are similar to those reported for HME but despite clinical similarities each disease may have unique features: a greater severity and higher case-fatality rate for HME, and, in USA, a higher prevalence of opportunistic infections may undergo for HGA. Opportunistic infections are not yet described in Europe where the disease appears generally milder. Older individuals and immune-compromised patients may have a considerably more severe course of the illness. Rashes have been reported only occasionally. Characteristic clusters of bacteria (morulae) can be observed in the cytoplasm of peripheral blood granulocytes. Laboratory parameters may show leukopenia, thrombocytopenia, increase in transaminases, CRP and ESR [86]. Acute Anaplasma infection may have a presentation similar to the initial phase of infection by tick-borne encephalitis virus, endemic in Central and northeastern Europe [87] Several cases presented as atypical pneumonitis [88]. One case with fever and facial dyplegia was described in Boston [89]. E. equi isolated from cases of equine infection was found to be identical to those isolated from human infection (HGA) in northern California [90]. Seroconversion for A. phagocytophilum, testing acute-phase

and convalescent-phase serum samples is a sensitive and specific serologic tool for clinical confirmation; increase in antibody titre remains elevated, even for years. Treatment with doxycycline usually results in complete cure. In Europe, the disease was first described in Slovenia in 1997 [91]. It is not I. scapularis, but I. ricinus that, in Europe, has the greatest vector responsibility. In Slovenia nucleotide sequences amplified by isolated agents of HGA were shown to be identical to the granulocytic agents isolated from the I. ricinus ticks [92]. In Europe serological evidence of human anaplasmosis was reported in most European Countries: in Spain, in the Czech Republic, in Slovenia, in Croatia, in France, Greece, Austria, Poland, Sweden, Denmark, Norway, Finland, The Netherlands [93-105]. Much less cases reported from Slovenia, Spain, Austria, Italy, The Netherlands, Sweden, Poland and France, have been confirmed by presence of morulae in circulating granulocytes, PCR based detection of the organism in the blood and a four fold increase in specific antibody [106-113].

The first case in children, in Slovenia, was described [114]. A case of infection with meningeal consequences, encephalopatia and seizures, was also reported [115]. Interestingly, a case of infection, fulfilling the criteria for confirmed HGA, in a sero-negative patient was observed in Sicily [116]. Serologic testing and genetic identification were also carried out in Sicily on a significant number of animal species, horses, donkeys, cattle, sheep, goats, dogs and guinea pigs. Dogs, sheep and goats were found to be reservoirs for Anaplasma [117]. An Italian research reported seropositivity for A. phagocytophilum in 6.3% of the human serum examined; 13.3% seropositivity was also found in sheep and 5-6% in dogs. Positivity for E. equi was found in horses with and without symptoms. The positivity in human serums, in pets and in stray dogs was confirmed with the identification of Anaplasma species circulating in I. ricinus [118, 119]. A nosocomial transmission of the disease was described in China [120].

#### HEE, *E. ewingii*

Several cases of HEE have been linked to E. ewingii, an agent previously reported as a cause of granulocytic ehrlichiosis in dogs [68]. E. ewingii is the only Ehrlichia species known to infect neutrophils. Because the organism has never been cultured, antigens are not available. Thus, infection may be diagnosed by DNA detected in clinical specimens via amplification of specific target by PCR assay. E. ewingii has the same vector and vertebrate hosts as HME, The lone star tick, namely A. americanum, is the vector of E. chaffeensis as well as E. ewingii. But E. ewingii seems to have a greater spectrum of prevalence in numerous tick species, in particular D. variabilis and R. sanguineus. The white-tailed deer (Odocoileus virgianus) was shown to be host and reservoir also of E. ewingii [121]. E. ewingii infection may be clinically indistinguishable from infection caused by E. chaffeensis and has symptoms and clinical courses

similar to HGA: is an acute, febrile illness with leukopenia, thrombocytopenia, anemia, hepatitis, accompanied by headhache, myalgia, arthralgia, vomiting, anorexia. The rash is less frequent than in HME. Severe manifestations include organ (renal and respiratory) failure, pulmonary infiltrates, encephalopathy, meningitis. Most patients with this form of *Ehrlichiosis* had different pathologies causing immune-suppression: transplantation, HIV infection, splenectomy, immunosuppressive drugs [70, 81].

#### Human infection caused by E. canis

The agent of canine monocytic ehrlichiosis (CME), *E. canis*, is an obligate intracellular gram-negative bacterium. Many years have passed since Donatien and Lestoquard described the haemorrhagic illness of dogs, linked to the infestation of ticks and caused by an organism similar to *Rickettsia* [122]. It was not, however, a *Rickettsia*, as believed initially, but an *Ehrlichia: E. canis*, genus defined in 1945, a name in honor of P. Ehrlich.

In 1986, a serious febrile illness (intense cephalalgy, myalgia, thrombocytopenia hypoxia, stupor) was described in a 51-year-old patient following a tick bite, complicated by kidney failure, gastrointestinal haemorrhage and systemic candidosis. The case was attributed to E. canis but later confirmed as E. chaffeensis [123]. The first human infection and culture isolation of E. canis was reported in 1996 in Lara, Venezuela, from a 27 years hold veterinarian, apparently chronically infected but asymptomatic. The strain was designated Venezuelan Human Ehrlichia (VHE) [124]. The isolated VHE sp., by 16S rRNA base sequence comparison was found to be closely related to E. canis. Antigenic and genetic characterization brought to the conclusion that VHE was a new strain or a subspecies of E. canis causing asymptomatic persistent infection in humans.

The 16S rRNA 1,408-bp sequence of VHE isolate, subsequently, was demonstrated identical to that of a Venezuelan Dog Ehrlichia (VDE) isolated from one dog blood sample and was closely related (99,9%) to that of E. canis Oklahoma. An intense circulation of the agent in dogs and ticks, R. sanguineus, moreover, was evidenced in the region, all isolates having the same genetic and antigenic profiles. These observations suggested that dog act as reservoir of human E. canis infection and that *R. sanguineus* serves as vector [125]. Human infections with E. canis in symptomatic patients were also reported from Lara State in Venezuela. Six in a group of 20 patients admitted to the Central Hospital in Lara State, with fever, malaise, nausea, vomiting, diarrhoea, haematological abnormalities were E. canis 16S rRNA gene PCR positive. Clinical signs, haematological parameters and age distribution of PCR negative patients were very similar. Patients were young, none of these patients was immuno-suppressed [126]. These observations, again, evidenced the intense circulation of E. canis and the fact that infection with this agent may

not be an isolated event in Venezuela. Clinical signs and symptoms caused by human infection with E. canis are similar to those presented in HME. Clinical reports vary from asymptomatic infection to severe illness with high-grade fever, headache, myalgia, nausea, vomiting, anorexia. Laboratory findings show thrombocytopenia, leukopenia, liver enzyme abnormalities. Meningitis and encephalitis may occur. Signs are similar in Rocky Mountain spotted fever, dengue fever, mononucleosis or influenza. Differential diagnosis in febrile episodes is important and may led to delay in initiating resolutive therapeutic intervention. From the epidemiological point of view serological cross reaction in E. canis, E. ewingii and E. chaffeensis infection may brought about incorrect definition of geographic distribution and consequent risk of human infections. Large distribution of the brown dog tick, R. sanguineus in other regions of the world, such as the Mediterranean area, were an intense circulation of E. canis was evidenced, may led to the suspicion that infection can be misdiagnosed and stress the need for further researches to define the effective risk of infection by *E. canis* in humans.

# Laboratory diagnosis

Comprehensive guidelines related to the diagnosis of tick-borne rickettsial diseases (*Rickettsiales Order*) and concerning the epidemiology, clinical approach, treatment and laboratory diagnosis, as already cited, have been provided by experts of CDC in Atlanta, GA, in USA and by the ESCMID Study Group on *Coxiella*, *Anaplasma*, *Rickettsia* and *Bartonella* diseases in Europe [72, 73].

The emerging of new, the high prevalence or the reemerging of old tick-borne bacterial diseases have intensified the need for diagnostic tests.

Methods in the diagnosis of vector-borne diseases were at the beginnings dependent upon blood smears examination, useful for the detection of Anaplasma and Ehlichia morulae in circulating blood cells during the acute phase of infection, serological detection of the antibody response by indirect immunofluorescence antibody test (IFA), ELISA or western immune-blotting. Rickettsiae were also identified using histological direct immunofluorescence methods on tissue biopsies of the eschar when present [127, 128]. Two or more serum samples, collected during the acute phase of infection and after two or three weeks, during the convalescent phase, are needed for serology. IFA test is the reference test used for antibody detection [129]. Different strain are used in different research centres as test antigens. Intracellular grown or cell-free antigen prepared by purification of infected cell culture, coated on glass slide and fixed with acetone or alcohol, are used for testing. Serological confirmation of infection requires seroconversion or at least  $a \ge 4$  fold increase in antibody titre. Immuno-reactive proteins of the external membrane from E. canis were recently used to monitor the antibody response and to attempt to develop specific ELISA [130, 131].

Isolation of germs from tissue and blood, in tissue cultures or in embryonic eggs, is difficult and requires laboratory equipments and trained personnel. Isolation of the agent requires blood samples collected during the acute phase of the infection. Although Anaplasma was able to resist for many days in samples kept at room temperature, blood samples must be kept at room temperature or at 4°C for not more than two days and frozen at -20°C if is needed to maintain infectivity for longer periods. Blood must be collected on EDTA, as heparinised samples may compromise results of PCR based methods. Blood smears for the observation of morulae in WBC must be prepared as soon as the blood is taken, air-dried and kept at room temperature. Cultivation need a level 3 biohazard laboratory. Cells, promyelocytic HL-60 leukemia cell line, are commonly used, maintained in RPMI-1640, antibiotic free medium, supplemented with glutamine and fetal bovine serum. 25 cm<sup>2</sup> flasks containing medium with 2 x 10<sup>5</sup> cells/ml are inoculated with 100  $\mu$ l of fresh blood or 0,5 ml of the leukocyte fraction of the frozen blood. Using Giemsa staining, morulae can be observed on days 3-7 [132, 133].

The development of DNA based approaches enhanced sensitivity, specificity and rapidity of a possible diagnosis, increased knowledge in epidemiological information, provided support to the clinicians for a better understanding of distribution and differences in the clinical features of these diseases. Molecular approaches have included PCR sequencing, RFLP analysis of amplified genes: the 16S rRNA gene, the 16S-23S rRNA intergenic transcribed spacer (ITS) region and many others. PCR assays targeting fragments of the most sensitive. To confirm identity, however, sequencing of the PCR products is necessary [134-136].

# **Order rickettsiales**

Improvements in molecular methods led to a modification of the *Rickettsiales Order*, which has recently undergone an important reorganization [137]. The *Order*, therefore, contains three families:

- Family *Rickettsiaceae*;
- Family Anaplasmataceae;
- Family *Bartonellaceae*.

From the *Family Rickettsiaceae* have been removed numerous elements. The *Rickettsia* genus has maintained the two "classic" groups of *Spotted Fevers* and *Typhus*. For the *Rickettsiae* of the *Scrub Typhus group*, which are different because do not have a peptoglican and lack an external capsule-like layer, a new genus has been created: *Orientia (Orientia tsutsugamushi)* [138].

All the members of the *Ehrlichia*, *Neorickettsia* and *Wolbachia* have been transferred to the *Anaplasmataceae* family. The reorganization of the genera within the family *Anaplasmataceae* was based on the comparison of sequences from rrs and groESL operon and on the complete sequencing of several species of the family.

Genetic analyses in this family, in fact, have identified four distinct clusters:

• Anaplasma;

- *Ehrlichia*;
- Neorickettsia;
- Wolbachia [139] (Fig. 1).

The Anaplasma genus of the Anaplasmataceae family now includes several species. Three species infect erytrocytes: Anaplasma marginale (A. marginale), responsible of a severe febrile haemolytic anemia in cattle. Dermacentor andersoni and Boophilus microplus are the vectors. Anaplasma centrale (A. centrale) produces the same disease, usually mild in cattle, Anaplasma ovis a pathogen of sheep and goats. Two species infect WBC: Anaplasma bovis. the agent of bovine anaplasmosis, transmitted by Rhipicephalus appendiculatus and Amblyomma variegatum, infects monocytes, and A. phagocytophilum (ex.: E. equi, HGA) has as targets granulocytic cells. Anaplasma *platys* the agent of cyclic thrombocytopenia in dogs, transmitted by R. sanguineus, infects platelets. Some genetic differences between A. marginale and A. *centrale*, that tend to cluster together and A. *phago*cytophilum, have suggested that these species may be a distinct genus. It was, in fact, proposed to separate A. phagocytophilum from the group and, eventually, return it to the genus Cytoecetes as Cytoecetes phagocytophila.

The *Ehrlichia* genus includes several human pathogens [140]: *E. canis, E. chaffeensis,* parasite circulating monocytes of humans and animals; *E. ewingii* infects granulocytes of dogs and man. *Ehrlichia ruminantium (E. ruminantium),* formerly *Cowdria ruminantium,* transferred to the genus *Ehrlichia* [141], where it forms a distinct clade, is the agent of a severe disease of ruminants, the *heartwater,* infects endothelial cells and, beside the heart (*hydropericardium: heartwater*), may causes encephalitis. DNA of *E. ruminantium* has been detected in young patients [142]. *Ehrlichia muris (E.* 

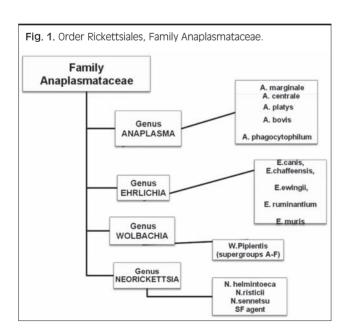

*muris*), which also forms a distinct clade in the genus, is transmitted by the tick *Haemaphysalis flava* and infects rodents. *E. muris* has not been identified, yet, as agent of human disease.

Perpetuation of the genus *Neorickettsia*, formerly *Ehrlichia* spp, depends on trematodes and not on ticks. *Neorickettsia helmintoeca* infects the salmonid fluke *Nanophyetus salmincola* and causes a febrile illness in bears and dogs. The Potomac horse fever, a febrile illness with intestinal troubles and diarrhoea in horses that have ingested aquatic insects contaminated with metacercaria, is caused by *Neorickettsia risticii*. Japanese and Malaysian residents that eat uncooked fish possibly contaminated by some kind of flukes infected with *Neorickettsia sennetsu* may develop a mononucleosis-like disease. The fluke *Stellantchasmus falcatus* hosts the SF agent, a *Neorickettsia* which has not been reported in mammalian infective events.

*Wolbachia* are intracellular bacteria found in arthropods and in filarial nematodes [143, 144]. *Wolbachia persica*, formerly included in the genus, has been reclassified as *Francisella persica*. *Wolbachia melophagi* has an undetermined taxonomic position and seems more like the gammaproteobacteria [145].

*Wolbachia pipientis*, the sole species of the genus, has a complex molecular diversity and, by polyphasic gene analysis, six main different groups have been identified, named, at the moment, *super-groups A-F* [146]. Genetic divergences among the different groups may suggest that each group may be a single species with different variants. The single name, however, is maintained until new data may better clarified taxonomy and phylogeny [147].

The family Bartonellaceae are important zoonotic pathogens. The number of known Bartonella spp is rapidly increasing; intermediate hosts are much more, in quantity and diversity, than previously thought, vectors are as well numerous and most of them not fully defined [148]. Various domestic and wild animals can serve as chronically infected reservoir hosts for various B. spp. Transmission is due to cat fleas but other vectors, ticks and biting flies, have been identified. Rochalimea has been included in the Bartonellaceae family. Cats can be infected with Bartonella henselae (B. henselae), Bartonella clarridgeiae (B. clarridgeiae), Bartonella bovis, Bartonella koehlerae (B. koehlerae), Bartonella quintana (B. quintana). Cats are an important reservoir and as many other species which act as reservoirs usually display chronic bacteriemia. Dogs can be infected by Bartonella vinsonii (B. vinsonii), B. henselae, B. clarridgeiae, Bartonella washoensis, Bartonella elizabethae (B. elizabethae), B. quintana. Dogs develop a disease spectrum similar to humans and may be sentinels for infections in humans and a good research model. 7 of 19 Bartonella species are potential pathogens for humans. B. quintana and B. henselae agents, respectively, of the trench fever and CSD, may also cause endocarditis and bacillary angiomatosis in immunodepressed patients. Bartonella bacilliformis is the agent of Carrion's disease. B. elizabethae and B. vinsonii berkhoffii

cause endocarditis, *Bartonella grahamii* (*B. grahamii*) neuroretinitis, *B. vinsonii arupensis* may affects the heart valves [149, 150]. Genetic analysis identified, at the moment, six evolutionary clusters. *B. henselae*, *B. koelherae* and *B. quintana* cluster togheter, as well as *B. vinsonii vinsonii* and *B. vinsoni berkhoffii*.

#### References

- [1] Walker DH, Dumler JS. *Emergence of the Ehrlichioses as human health problems*. Emerg Inf Dis 1996;2:18-29.
- [2] WHO MZCP Bulletin 2003;57.
- [3] WHO-MZCP. *Rickettsiology: new trends and perspectives*. Medit J Infect Paras Dis 1995;10:187-96.
- [4] Bakken JS, Dumler JS, Chen SM, Eckman MR, Van Etta LL, Walker DH. *Human granulocytic E. in the upper Midwest United States. A new species emerging.* JAMA 1994;272:212-8.
- [5] Sidoti E, Rhalem A, Sahibi H, Mansueto S, Tringali G. *Tick-borne zoonoses in the Mediterranean area*. Giorn It Mal Infet 2005;11:11-8.
- [6] McDade J. New emerging pathogens. Int J Clin Pract 2000;115:55-9.
- [7] Parola P, Davoust B, Raoult D. Tick and flea-borne rickettsial emerging zoonoses. Vet Res 2005;36:469-92.
- [8] Flicek BF. Rickettsial and other tick-borne infection. Crit Care Nurs Clin North Am 2007;19:27-38.
- [9] Sreekumar C, Morphology and staining characteristics of Ehrlichia bovis. Comp Immun Microbiol Infect Dis 1996;19:79-83.
- [10] Manangan JS, Schweitzer SH, Nibbelink N, Yasbley M, Gibbs S, Wimberly MC. Habitat factors influencing distribution of Anaplasma phagocytophilum and Ehrlichia chaffeensis in the Mississipi alluvial valley. Vector Borne Zoonotic Dis 2007;29:12-8.
- [11] Bengis RG, Leighton FA, Fischer JR, Artois M, Morner T, Tate CM. *The role of wildlife in emerging and re-emerging zoonoses*. Rev Sci Tech Off Int Epiz 2004;23:497-11.
- [12] De Meneghi D. Wildlife, environment and re-emerging zoonoses, with special reference to sylvatic tick-borne zoonoses in northwestern Italy. Ann Ist Super Sanità 2006;42:405-9.
- [13] Paddock CD, Yasbley MJ. Ecological havoc, the rise of whitetailed deer and the emergence of Amblyomma americanumassociated zoonoses in the United States. Curr Top Microbiol Immunol 2007;315:289-24.
- [14] Varela-Stokes AS. Transmission of Ehrlichia chaffeensis from lone star ticks (A. americanum) to white-tailed deer (Odocoileus virginianus). J Wildl Dis 2007;43:376-81.
- [15] Varela AS, Stallknecht DE, Yabsley MJ, Moor VA 4<sup>th</sup>, Howerth EW, Davidson WR, et al. *Primary and secondary infection with Ehrlichia chaffeensis in white-tailed deer (Odocoileus virginianus)*. Vector Borne Zoonotic Dis 2005;5:48-55.
- [16] Dugan VG, Gaydos JK, Stallknecht DE, Little SE, Beall AD, Mead DG. Detection of Ehrlichia spp in raccoons (Procyon lotor) from Georgia. Vector Borne Zoonotic Dis 2005;5:162-71.
- [17] Nijhof AM, Bodaan C, Postigo M, Nieuwenhuijs H, Opsteegh M, Franssen L, et al. *Ticks and associated pathogens collected from domestic animals in The Netherlands*. Vector Borne Zoonotic Dis 2007;7:585-95.
- [18] Cao WC, Zhan L, He J, Foley JE, De Vlas SJ, Wu XM, et al. Natural Anaplasma phagocytophilum infection of ticks and rodents from a forest area of Jilin Province, China. Am J Trop Med Hyg 2006;75:664-8.
- [19] Cao WC, Zhao QM, Zhang PH, Yang H, Wu XM, Wen BH, et al. Prevalence of Anaplasma phagocytophila and Borrelia burgdorferi in Ixodes persulcatus ticks from northeastern China. Am J Trop Med Hyg 2003;68:547-50.

15

*Bartonella bacilliformis* and *B. clarridgeiae* seem to be divergent species. A cluster includes *Bartonella tribocorum*, *B. elizabethae*, *B. grahamii* and a group of strains associated with rodents indigenous of the Old World and an other one includes bacteria isolated from various rodents belonging to native species of the New World [151, 152].

- [20] Kim CM, Kim MS, Park MS, Park JH, Chae JS. Identification of E. chaffensis, Anaplasma phagocytophilum and A. bovis in Haemaphysalis longicornis and Ixodes persulcatus ticks from Korea. Vector Borne Zoonotic Dis 2003;3:17-26.
- [21] Ohashi N, Inayoshi M, Kitamura K, Kawamori F, Kawaguchi D, Nishimura Y, et al. *Anaplasma phagocytophilum infected ticks, Japan.* Emerg Infect Dis 2005;11:1780-3.
- [22] Alekseev AN, Dubinina HV, Van der Pol I, Schouls LM. Identification of Ehrlichia spp. and Borrelia burgdorferi in Ixodes ticks in the Baltic regions of Russia. J Clin Microbiol 2001;39:2237-42.
- [23] Zeidner NS, Burkot TR, Massung R, Nicholson WI, Dolan ME, Rutheford JS. Transmission of the agent of human granulocytic ehrlichiosis by Ixodes spinipalpis ticks: evidence of an enzootic cycle of dual infection with Borrelia burgdorferi in northern Colorado. J Infect Dis 2000;12:616-9.
- [24] Burkot TR, Maupin GO, Schneider BS, Denatale C, Happ CM, Rutheford JS. Use of sentinel host system to study the questing behavior of Ixodes spinipalpis and its role in the transmission of Borrelia bissetii, human granulocytic ehrlichiosis and Babesia microti. Am J Trop Med Hyg 2001;65:293-9.
- [25] Bown KJ, Begon M, Bennett M, Woldehiwet Z, Ogden NH. Seasonal dynamics of Anaplasma phagocytophila in a rodenttick (Ixodes trianguliceps) system, United Kingdom. Emerg Infect Dis 2003;9:63-70.
- [26] Santos AS, Santos-Silva MM, Almeida VC, Bacellar F, Dumler JS. Detection of Anaplasma phagocytophilum DNA in Ixodes ticks (Acari: Ixodidae) from Madeira Island and Setubal District, Mainland Portugal. Emerg Infect Dis 2004;10:1643-8.
- [27] Pancholi P, Kolbert CP, Mitchell PD, Reed XD jr, Dumler JS, Bakken JS, et al. *Ixodes dammini as a potential vector of human* granulocytic ehrlichiosis. J Infect Dis 1995;172:1007-12.
- [28] Sixl W, Petrovec M, Marth E, Wust G, Stunzner D, Schweiger R. Investigation of Anaplasma phagocytophila infection in Ixodes ricinus and Dermacentor reticulatus ticks in Austria. Ann N Y Acad Sci 2003;990:94-97.
- [29] Holden K, Boothby IT, Anand S, Massung RF. Detection of Borrelia burgdorferi, Ehrlichia chaffeensis and Anaplasma phagocytophilum in ticks (Acari:Ixodidae) from a coastal region of California. J Med Entomol 2003;40:534-39.
- [30] Deutel H, Dippel C, Oehme R, Harteit K, Schettler E. Evidence for an increased geographical distribution of Dermacentor reticulatus in Germany and detection of Rickettia spp Rp A4. Int J Med Microbiol 2006;296:149-56.
- [31] Zygner W, Wedrychowicz H. Occurrence of hard ticks in dogs from Warsaw area. Ann Agric Environ Med 2006;13:355-9.
- [32] Goethert HK, Telford SR 3<sup>rd</sup>. Enzootic transmission of the agent of human granulocytic ehrlichiosis among cottontail rabbits. Am J Trop Med Hyg 2003;68:633-7.
- [33] Davoust B. Ehrlichiose canine. Summa 1994;2:35-44.
- [34] Baneth G. Survey of Ehrlichia canis antibodies among dogs in *Israel*. Vet Rec 1997;1:138-44.
- [35] Bobin G. Syndrome hemorrhagique thrombotique thrombocytopenique du chien en Tunisie. Revue de Path Gen 1962;317:62-65.
- [36] Botros BAM. Canine ehrlichiosis in Egypt: seroepidemiologic survey. Ondersteepoort J Vet Res1995;62:41-5.
- [37] Bacellar F, Dawson JE, Silveira CA, Filipe AR. Antibodies

against Rickettsiaceae in dogs of Setubal, Portugal. Eur J Pub Health 1995;3:100-2.

- [38] Agiurre E, Sainz A, Dunner S, Amusategui I, Lopez L, Rodriguez-Franco F, et al. *First isolation and molecular characterization of Ehrlichia canis in Spain*.Vet Parasitol 2004;125:365-72.
- [39] Mylonakis ME, Koutinas AF, Baneth G, Polizopoulou Z, Fytianou A. Mixed Ehrlichia canis, Hepatozoon canis and presumptive Anaplasma phagocytophilum infection in a dog. Vet Clin Pathol 2004;33:249-51.
- [40] Gothe R. Ehrlichia canis infections of dogs in Germany. Epidemiology, diagnosis, therapy and prophylaxis. Tierarztl Prax Ausg K Klientiere Heimtiere 1998;26:396-401.
- [41] Pusterla N, Pusterla JB, Deplazes P, Wolfensberger C, Muller W, Horauf A, et al. Seroprevalence of Ehrlichia canis and of canine granulocytic Ehrlichia infection in Dogs in Switzerland. J Clin Microbiol 1998;36:3460-62.
- [42] Gould DJ, Murphy K, Rudorf H, Crispin SM. Canine monocytic ehrlichiosis presenting as acute blindness 36 months after importation into the UK. J Small Animal Practice 2000;41:263-5.
- [43] Egenvall A, Bonnett BN, Gunnarsson A, Hedhammar A, Shoukri M, Bornstein S, Artursson K. Seroprevalence of granulocytic Ehrlichia spp. and Borrelia burgdorferi sensu lato in Swedish dogs. J Infect Dis 2000;32:19-25.
- [44] Ploneczka K, Smieleswka-Los E. Wystepowanic przciwcial swoistych dla Ehrlichia canis upsow z terenu poludniowo-zachodniej Polski. Med Wet 2003;59:1005-8.
- [45] Zandvliet MM, Teske E, Piek CJ. Ehrlichia and Babesia infections in dogs in The Netherlands. Tijdschrift voor diergeneeskdunde 2004;129:740-5.
- [46] Brouqui P. Serological evaluation of E. canis infections in military dogs in Africa and Reunion Island. Vet Parasitol 2007;47:194-98.
- [47] Ewing SA. Canine Ehrlichiosis. Adv Vet Sci Comp Med 1969;331:13-6.
- [48] Pennisi G. Ehrlichiosi del cane: segnalazione di alcuni casi osservati in Sicilia. Atti XLV Convegno Naz Vet 1987;509:41-4.
- [49] Baldelli R. Ehrlichiosi canina: segnalazione di alcuni casi in Sardegna. Il Progr Vet 1994;585:49-52.
- [50] Buonavoglia D, Sagazio P, Gravino EA. Serological evidence of Ehrlichia canis in dogs in southern Italy. New Microbiol 1995;18:83-6.
- [51] Parzy D. Canine Ehrlichioses in Senegal. Med Trop 1991;59:51-4.
- [52] Mattewman LA. Infection with Babesia canis and E. canis in dogs in Zimbabwe. Vet Res 1993;344:133-7.
- [53] Sahibi H, Rhalem A. Seroprevalence of canine ehrlichiose in Morocco. New trends and perspective in rickettsial diseases. Workshop, Sciacca, Italy 1997.
- [54] Murphy GL, Ewing SA, Whitworth LC, Fox JC, Kocan AA. A molecular and serologic survey of Ehrlichia canis, E. chaffeensis and E.ewingii in dogs and ticks from Oklahoma. Vet Parasitol 1998;79:325-9.
- [55] Tringali G, Vitale G, Sahibi H, Rhalem A, Mocciaro C, Mansueto S. *Epidemiology of Ehrlichia in Western Sicily: prevalence of E. antibodies in human and animal sera.* Acta Med. Mediterranea 2001;17:161-6.
- [56] Coppede JS, Pereira AL, Oliveira LP, Roberto PG, Benedetti RB, Zucoloto LB, et al. *Molecular evaluation of the incidence* of Ehrlichia canis, Anaplasma platys and Babesia spp. in dogs from Riberao Preto, Brazil. Vet J 2007;5:12-22.
- [57] De Paiva Diniz PP, Schwartz DS, De Morais HS, Breitschwerdt EB. Surveillance for zoonotic vector-borne infections using sick dogs from Southeastern Brazil. Vector Borne Zoonotic Dis 2007;20:102-9.
- [58] Pinyoowong D, Jittapalapong S, Suksawat F, Stich RW, Thamchaipenet A. Molecular characterization of Thai Ehrlichia canis and Anaplasma platys strains detected in dogs. Infect Genet Evol. 2007;19:52-61.

- [59] Ndip LM, Ndip RN, Esemu SN, Dickmu VL, Fokam EB, Walker DH, et al. *Ehrlichial infection in Cameroonian ca*nines by Ehrlichia canis and Ehrlichia ewingii. Vet Microbiol 2005;111:59-66.
- [60] Ndip LM, Ndip RN, Ndive VE, Awuh JA, Walker DH, Mc-Bride JW. Ehrlichia species in Rhipicephalus sanguineus ticks in Cameroon. Vector Borne Zoonotic Dis 2007;7:221-7.
- [61] Harrus S, Day MG, Waner T, Bark H. Presence of immune complexes and absence of antinuclear antibodies in sera of dogs naturally and experimentally infected with Ehrlichia canis. Vet Microbiol 2001;83:343-9.
- [62] Cerandolo R. Piodermite ricorrente associata a ehrlichiosi nel pastore tedesco. Veter Derm 1998;9:135-42.
- [63] Dumler JS, Walker DH. Tick-borne ehrlichiosis. Lancet Infect Dis 2001;4:21-8.
- [64] Apperson CS, Engber B, Nicholson W, Mead DG. Tick-borne diseases in North Carolina: is "Rickettsia ambliommii" a possible cause of rickettsiosis reported as rocky mountain spotted fever? Vector-borne Zoonotic Dis 2008;8:597-606.
- [65] Olano J, Walker DH. Human Ehrlichiosis. Med Clin North Amer 2002;86:375-92.
- [66] Anderson BE, Dawson JE, Jones DC, Wilson KH. Ehrlichia chaffensis a new species associated with human ehrlichiosis. J Clin Microbiol 1991;2:2838-42.
- [67] Chen S, Dumler JS, Bakken JS, Walker DH. Identification of a granulocytotropic E. sp. as the etiologic agent of human disease. J Clin Microbiol 1994;32:589-95.
- [68] Buller RS, Arens M, Hmiel SP, Paddock CD, Sumner JW, Rikihisa Y. Ehrlichia ewingii, a newly recognized agent of human ehrlichiosis. New Engl J Med 1999;341:148-55.
- [69] Myers SA, Sexton DJ. Dermatologic manifestations of arthropod-borne diseases. Infect Dis Clin North Am 1994;8:689-12.
- [70] Paddock CD, Folk SM, Shore GM, Machado LJ, Huycke MM, Slater LN. Infections with E. chaffensis and E. ewingii in persons coinfected with HIV. Clin Infect Dis 2001;33:1586-94.
- [71] Prince LK, Shah AA, Martinez LJ, Moran KA. *Ehlichio-sis: making the diagnosis in the acute setting*. South Med J 2007;100:825-8.
- [72] Chapman AS, Bakken JS, Folk SM, Paddock CD. Diagnosis and management of tick-borne rickettsial diseases: Rocky Mountain spotted fever, ehrlichioses anaplasmosis, United States: a practical guide for physicians and other healthcare and public health professional. MMWR Reccom Rep 2006;55:1-27.
- [73] Brouqui P, Bacellar F, Baranton G, Birtles RJ, Bjoërsdorff A, Blanco JR, et al.; ESCMID Study Group on Coxiella, Anaplasma, Rickettsia and Bartonella; European Network for Surveillance of Tick-Borne Diseases. *Guidelines for the diagnosis of tick-borne bacterial diseases in Europe*. Clin Microbiol Infect 2004;10:1108-32.
- [74] Lockart JM, Davidson WR, Stallnecht DE, Dawson JE, Little SE. Natural history of Ehrlichia chaffeensis (Rickettsiales: Ehrlichieae) in the piedmont physiografic province of Georgia. J Parasitol 1997;83:887-94.
- [75] Morais F. First European case of Ehrlichiose. Lancet 1999; 338:1633-6.
- [76] Pierard D, Levtchenko E, Dawson JE. Ehrlichiosis in Belgium. Lancet 1995;346:1233-4.
- [77] Sumption KJ, Wright DJM, Cutler SJ. *Human Ehrlichiosis in the UK*. Lancet 1995;346:1487-8.
- [78] Dumler JS, Madigan JE, Pusterla N, Bakken JS. Ehrlichioses in humans: epidemiology, clinical presentation, diagnosis and treatment. Clin Infect Dis 2007;45:545-51.
- [79] Carter N, Miller NR. Fourth nerve palsy caused by Ehrlichia chaffeensis J Neurophthalmol 1997;17:47-50.
- [80] Stone JH, Dierberg K, Aram G, Dumler JS. Human monocytic ehrlichiosis. JAMA 2004;92:2263-70.

- [81] Sadfar N, Love RB, Maki DG. Severe Ehrlichia chaffensis infection in a lung transplant recipient: a review of ehrliquiosis in the immunocompromised patients. Emerg Infect Dis 2002;8:320-3.
- [82] Santos F, Schutze GE, Jacobs RF. Human monocytic ehrlichiosis in children Pediatrics 1997;100:1-10.
- [83] Martinez MC, Gutierrez CN, Monger F, Ruiz J, Watts A, Mijares VM, et al. *Ehrlichia chaffeensis in child*, *Venezuela*. Emerg Infect Dis 2008;14:519-20.
- [84] Gutierrez CN, Martinez MC, Sanchez E, De Vera M, Rojas M, Ruiz J, et al. Cultivation and molecular identification of Ehrlichia canis and Ehrlichia chaffeensis from a naturally coinfected dog in Venezuela. Vet Clin Pathol 2008;37:258-65.
- [85] Dumler JS, Asanovich KM, Bakken JS, Richter P, Kimsey R, Madigan JE. Serological cross-reactions among Ehrlichia equi, Ehrlichia phagocytophila and human granulocytic Ehrlichia. J Clin Microbiol 1995;33:1098-103.
- [86] Bakken JS, Dumler JS. Clinical diagnosis and treatment of human granulocytotropic anaplasmosis. Ann. N Y Acad Sci 2006;1078:236-47.
- [87] Lotric-Furlan S, Petrovec M, Avsic-Zupanc T. Epidemiological, clinical and laboratory distinction between human granulocytic ehrlichiosis and the initial phase of tick-borne encephalitis. Wien Klin Wochenschr 2002;114:636-40.
- [88] Remy V, Hansmann Y, De Martino SJ. Human anaplasmosis presenting as atypical pneumonitis in France. Clin Infect Dis 2003;37:846-8.
- [89] Lee FS, Chu FK, Tackey M, Wu AD, Atri A, Wessels MR. Human granulocytic E. presenting as facial diplegia in a 42 year old woman. Clin Infect.Dis 2000;31:1288-91.
- [90] Chae JS, Foley JE, Dumler JS, Madigan JE. Comparison of the nucleotide sequences of 16S rRNA, 44 Ep-ank and groES heat shock operon genes in naturally occurring Ehrlichia equi and human granulocytic ehrlichiosis agent isolates from Northern California. J Clin Microbiol 2000;38:1364-9.
- [91] Petrovec M, Lotric-Furlan S, Zupanc TA, Strie F, Brouqui P, Roux V, et al. *Human disease in Europe caused by a granulocytic Ehrlichia species*. J Clin Microbiol 1997;35:1556-9.
- [92] Petrovec M, Sumner JW, Nicholson WL, Childs JE, Strie F, Barlic J, et al. Identity of ehrlichial DNA sequences derived from Ixodes ricinus ticks with those obtained from patients with human granulocytic ehrlichiosis in Slovenia. J Clin Microbiol 1999;37:209-10
- [93] Brouqui P, Dumler JS, Lienhard R. Human granulocytic Ehrlichiosis in Europe Lancet 1995;346:782-3.
- [94] Misic-Majerus L, Bujic N, Madaric V, Avsic-Zupanc T, Milinkovic S. *Human anaplasmosis (ehrlichiosis)*. Acta Med Croatica 2006;60:411-9.
- [95] Toplolovec J, Puntaric D, Antolovic-Pozgain A, Vukovic D, Topolovec Z, Milas J, et al. Serologically detected "new" tick-borne zoonoses in Eastern Croatia. Croatian Med J 2003;44:626-9.
- [96] Oteo JA, Gil H, Barral M. Presence of granulocytic Ehrlichia in ticks and serological evidence of human infection in La Rioja, Spain. Epidemiol Infect 2001;127:353-8.
- [97] Grzeszczuk A, Stanczak J, Kubica-Biernat B. Serological and molecular evidence of human granulocytic ehrlichiosis focus in the Bialowleza Primeval Forest (Puszcza Bialowleska), Northeastern Poland. Eur J Clin Microbiol Infect Dis 2002;21:6-11.
- [98] Pusterla N, Weber R, Wolfensberger C. Serological evidence of human granulocytic ehrlichiosis in Switzerland. Eur J Clin Microbiol Infect Dis 1998;17:207-9.
- [99] Hulinska D, Votypka J, Plch J. Molecular and microscopical evidence of Ehrlichia spp. and Borrelia burgdorferi sensu lato in patients, animals and ticks in the Czech Republic. New Microbiol 2002;25:437-48.
- [100] Hunfeld KP, Brade V. Prevalence of antibodies against the human granulocytic ehrlichiosis agent in Lyme borreliosis patients from Germany. Eur J Clin Microbiol Infect Dis 1999;18:21-4.

- [101] Fingerle V, Goodman JL, Johnson RC, Kurtti TJ, Munderloh UG, Wilske B. Human granulocytic ehrlichiosis in southern Germany: increased seroprevalence in high-risk groups. J Clin Microbiol 1997;35:3244-7.
- [102] Daniel SA, Manika K, Arvanitidou M. Serologic evidence of human granulocytic ehrlichiosis, Greece. Emerg Infect Dis 2002;8:643-4.
- [103] Walder G, Tiwald G, Dierich MP. Serological evidence for human granulocytic ehrlichiosis in Western Austria. Eur J Clin Microbiol Infect Dis 2003;22:543-7.
- [104] Skarphedinsson S, Sogaard P, Pedersen C. Seroprevalence of human granulocytic ehrlichiosis in high-risk groups in Denmark. Scand J Infect Dis 2001;33:206-10.
- [105] Bakken JS, Krueth J, Tilden. Serological evidence of human granulocytic ehrlichiosis in Norway Eur J Clin Microbiol Infect Dis 1996;15:829-32.
- [106] Lotric-Furlan S, Petrovec M, Avsic-Zupanc T, Strle F. Human granulocytic ehrlichiosis in Slovenia. Ann N Y Acad Sci 2003;990:279-84.
- [107] Lotric-Furlan S, Rojko T, Petrovec M, Avsic-Zupanc T, Strie F. Epidemiological, clinical and laboratory characteristics of patients with human granulocytic anaplasmosis in Slovenia. Wien Klin Wochenschr 2006;118:708-13.
- [108] Bjoersdorff A, Wittesjo B, Berglun. Human granulocytic ehrlichiosis as a common cause of tick-associated fever in Southeast Sweden: report from a prospective clinical study. Scand J Infect Dis 2002;34:187-91.
- [109] Karlsson U, Bjoersdorff A, Massung RF. Human granulocytic ehrlichiosis: a clinical case in Scandinavia. Scand J Infect Dis 2001;33:73-4.
- [110] an Dobbenburgh A, van Dam AP, Fikrig E. Human granulocytic ehrlichiosis in western Europe.N Engl J Med 1999;340:1214-6.
- [111] Oteo JA, Blanco JR, Martinez DA. First report of human granulocytic ehrlichiosis from southern Europe (Spain). Emerg Infect Dis 2000;6:430-2.
- [112] Walder G, Falkensammer B, Aigner J. First documented case of human granulocytic ehrlichiosis in Austria. Wien Klin Wochenschr 2003;115:263–6.
- [113] Tylewska-Wierzbanowska S, Chmielewski T, Kondrusik M. First cases of acute human granulocytic ehrlichiosis in Poland. Eur J Clin Microbiol Infect Dis 2001;20:196-8.
- [114] Arnez M, Petrovec M, Lotric-Furlan S. First European pediatric case of human granulocytic ehrlichiosis. J Clin Microbiol 2001;39:4591-2.
- [115] Young NP, Klein CJ. Encephalopathy with seizures having PCR-positive Anaplasma phagocytophilum and Ehrlichia chaffeensis. Eur J Neurol 2007;14:3-4.
- [116] de la Fuente J, Torina A, Naranjo V, Caracappa S, Di Marco V, Alongi A, et al. *Infection with Anaplasma phagocytophilum* in a sieronegative patient in Sicily, Italy.Ann Clin Microbiol Antimicrob 2005;3:4-5.
- [117] Torina A, Vicente J, Scimeca S, Turlà R, Nicosia S, Di Marco V, et al. Observed prevalence of tick-borne pathogens in domestic animals in Sicily, Italy, during 2003-2005. Zoonoses Public Health 2007;54:8-15.
- [118] Lillini E, Macrì G, Proietti G, Scarpulla M. New findings on anaplasmosis caused by infection with Anaplasma phagocytophilum. Ann N Y Acad Sci 2006;1081:360-70.
- [119] Calza L, Manfredi R, Chiodo F. *Tick-borne* infections. Rec. Prog. Med 2004;95:403-13.
- [120] Zhang L, Liu Y, Ni D, Li Q, Yu Y, Yu XJ, et al. Nosocomial transmission of human granulocytic anaplasmosis in China. JAMA 2008;300:2263-70.
- [121] Yabsley MJ, Varela AS, Tate CM, Dugan VG, Stallknecht DE, Little SE, et al. *Ehrlichia ewingii infection in white-tailed deer* (Odocoileus virginianus). Emerg Infect Dis 2002;8:668-71.

- [122] Donatien A, Lestoquard F. Existence en Algerie d'une Rickettsia du chien. Bull Soc Path Exot 1935; 28:418-9.
- [123] Maeda K, Markowitz N, Hawley RC, Ristic M, Cox D, Mc-Dade JE. Human infection with Ehrlichia canis, a leucocytic Rickettsia. New Engl J Med 1987;316:853-6.
- [124] Perez M, Rikihisa Y, Wen B. Ehrlichia canis-like agent isolated from a man in Venezuela: antigenic and genetic characterization. J Clin Microbiol 1996;34:2133-9.
- [125] Unver A, Perez M, Orellana N, Huang H, Rikihisa Y. Molecular and antigenic comparison of Ehrlichia canis isolates from dogs, ticks, and a human in Venezuela. J Clin Microbiol 2001;39:2788-93.
- [126] Perez M, Bodor M, Zhang C, Xiong Q, Rikihisa Y. Human infection with Ehrlichia canis accompanied by clinical signs in Venezuela. Ann N Y Acad Sci 2006;1078:110-7.
- [127] Montenegro MR, Mansueto S, Hegarty BC. The histology of "tache noires" of Boutonneuse fever and demonstration of R. conorii in them by immunofluorescence. Virchows Arch 1983;400:309-17.
- [128] Walker DH, Cain BG, Olmstead PM. Specific diagnosis of Rocky Mountain Spotted Fever by immunoofluorescent demonstration of R. rickettsii in cutaneous lesions. Am J Clin Pathol 1978;69:619-23.
- [129] Brouqui P, Salvo E, Dumler JS. Diagnosis of granulocytic ehrlichiosis in humans by immunofluorescence assay. Clin Diagn Lab Immunol 2001;8:199-202.
- [130] Lopez L, Venteo A, Aguirre E. Development of a sensitive and specific indirect enzyme-linked immunosorbent assay based on a baculovirus recombinant antigen for detection of specific antibodies against Ehrlichia canis. J Vet Diagn Invest 2007;19:635-42.
- [131] McBride JW, Corstvet RE, Gaunt SD, Boudreaux C, Guedry T, Walker DH. *Kinetics of antibody response to Ehrlichia canis immunoreactive Proteins*. Infect Immun 2003;71:2516-24.
- [132] Goodman JL, Nelson C, Vitale B. Direct cultivation of the causative agent of human granulocytic ehrlichiosis. N Engl J Med 1996;334:209-15.
- [133] Bjoersdorff A, Bagert B, Massung RF. Isolation and chacterization of two European strains of Ehrlichia phagocytophila of equine origin. Clin Diagn Lab Immunol 2002;9:341-43.
- [134] Edelman DC, Dumler JS. Evaluation of an improved PCR diagnostic assay for human granulocytic ehrlichiosis. Mol Diagn 1996;1:41-9.
- [135] Massung RF, Slater KG. Comparison of PCR assays for detection of the agent of human granulocytic ehrlichiosis, Anaplasma phagocytophilum. J Clin Microbiol 2003;41:717-22.
- [136] Parola P, Roux V, Camicas JL, Baradji I, Brouqui P, Raoult D. Detection of ehrlichiae in African ticks by polymerase chain reaction. Trans R Soc Trop Med Hyg 2000;94:707-08.

- [137] Dumler JS, Barbet AF, Bekker CP, Dasch GA, Palmer JH, Ray SC, et al. *Reorganization of genera in the families Rickettsiaceae and Analasmataceae in the order Rickettsiales: unification of some species of Ehrlichia with Anaplasma, Cowdria with Ehrlichia and Ehrlichia with Neorickettsia, descriptions of six new species combinations and designation of Ehrlichia equi and HGE agent subjective synonyms of Ehrlichia phagocytophila.* Int J Syst Evol Microbiol 2001;51:2145-65.
- [138] Tamura A, Ohashi N, Urakami H, Hiyamamura S. Classification of Rickettsia tsutsugamushi in a new genus: Orientia gen nov as Orientia tsutsugamushi comb nov. Int J Syst Bact 1995;45:589-91.
- [139] Brouqui P, Matsumoto K. Bacteriology and phylogeny of Anaplasmataceae. In: Raoult D. Parola F, eds. Rickettsial diseases. London: CRC Press 2007, pp. 179-198.
- [140] Popov VL, Han VC, Chen SM, Dumler JS, Feng HM, Andreadis TG, et al. Ultrastructural differentiation of the genogroups in the genus Ehrlichia.JMed Microbiol 1998;47:235-51.
- [141] Kelly PJ, Mattewman LA, Mahan SM, Semu S, Peter T, Mason PR, et al. Serological evidence for antigenic relationships between Ehrlichia canis and Cowdria ruminantium. Res Vet Sci 1994;56:170-4.
- [142] Allsopp MT, Louw M, Meyer BC. Ehrlichia ruminantium: an emerging human pathogen? Ann N Y Acad Sci 2005;1063:358-60.
- [143] Werren JH. Biology of Wolbachia. Annu Rev Entomol 1997;42:587-609.
- [144] Taylor MJ, Hoerauf A. Wolbachia bacteria of filarial nematodes. Parasitol Today 1999;15:437-42.
- [145] La Scola B, Bandi C, Raoult D. Wolbachia. In: Brenner DJ, Krieg NR, Staley IT, Garrity GM, eds. The Proteobacteria, Part C, Bergey's Manual of Systematic Bacteriology. New York: Springer 2005:138-43.
- [146] Casiraghi M, Bordenstein SR, Baldo L, Lo N, Beninati T, Wernegreen JJ, et al. *Phylogeny of Wolbachia pipientis* Microbiology 2005;151:4015-22
- [147] Taylor MJ, Bandi C, Hoerauf A. Wolbachia bacterial endosymbionts of filarial nematodes. Adv Parasitol 2005;60:245-84.
- [148] Mogollon-Pasapera E, Otvos L jr, Giordano A, Cassone M. Bartonella emerging pathogens or emerging awareness? Int J Infect Dis 2009;13:3-8.
- [149] Breischwerdt EB. Feline bartonellosis and cat scratch disease Vet Immunol Immunopathol 2008;123:167-71.
- [150] Chomel BB, Boulouis HJ, Maruyama S, Breischwerdt EB. Bartonella species in pets and effect on human health. Emerg Infect Dis 2006;12:389-94.
- [151] Houpikian P, Raoult D. Molecular phylogeny of the genus Bartonella: what is the current knowledge? FEMS 2001;200:1-7.
- [152] Zeaiter Z, Liang Z, Raoult D. Genetic classification and differentiation of Bartonella species based on comparison of partial ftsZ gene sequences. J Clin Microbiol 2002;210:3641-47.

- Received on August 5, 2008. Accepted on December 13, 2008.
- Correspondence: Prof. E. Sidoti, University of Palermo, Department of Sciences for Health Promotion "G.D'Alessandro", Polyclinic, via del Vespro 133, 90127 Palermo, Italy - Tel. +39 091 6553613 - Fax +39 091 6553613/6553641 - E-mail: esidoti@unipa.it